**Supplementary Figure 1:** Histological analysis using Safranin O/fast green staining of 6 months old PPAR  $\gamma$  KO mice and control mice showed no signs of cartilage degeneration (n=4; Magnification:  $\times 40$ ).

Supplementary Figure 1

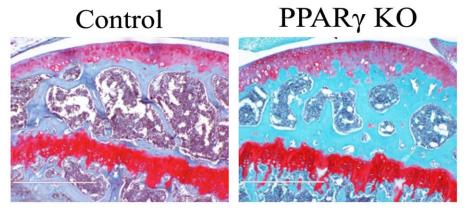

6 months old mice